Increased  
cellularity

Mild  
pleomor-  
phism  
of spindle  
cells



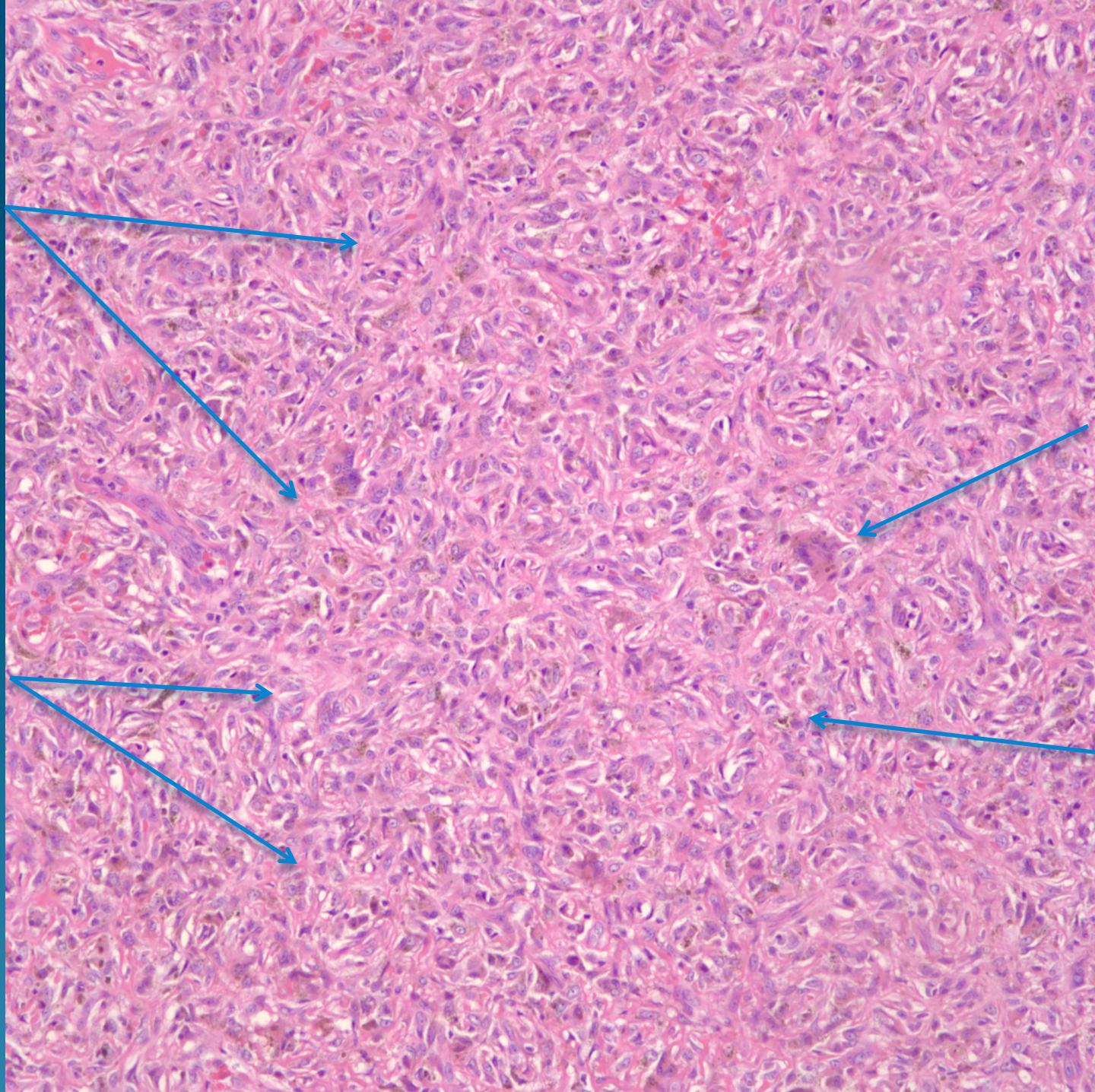

Giant cells,  
some of  
The  
Touton  
type

Hemosi-  
derin



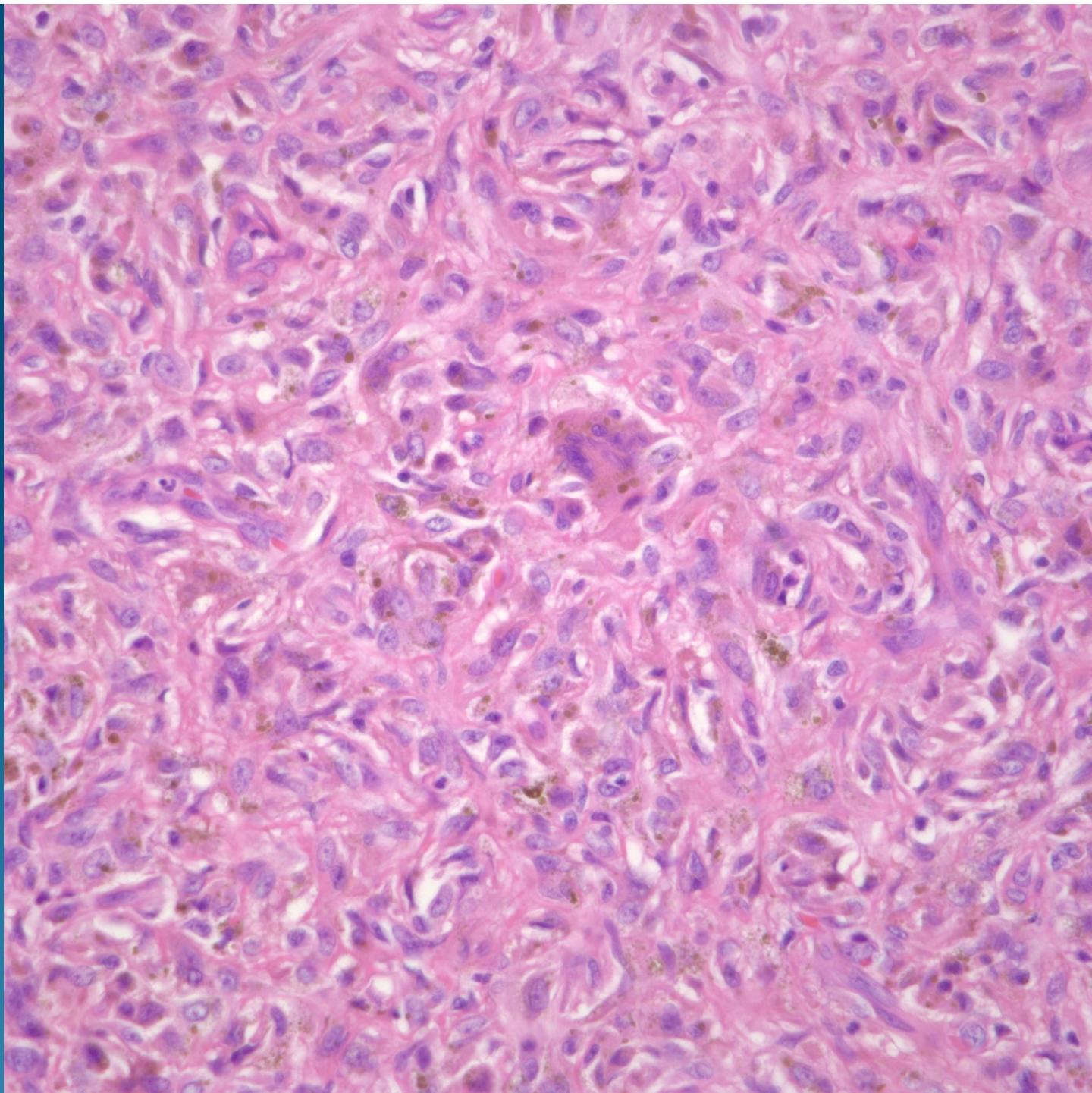

# What is the best diagnosis?

- A. Dermatofibroma
- B. Dermatofibrosarcoma protuberans
- C. Atypical fibroxanthoma
- D. Fibrosarcoma
- E. Malignant melanoma

# Cellular Dermatofibroma

